

Journal of Ophthalmic Research and Practice



Case Report Cornea and Refractive

Tenons patch graft in management of old corneal tear – A case report

Vineet Pramod Joshi¹, Bikram Dam¹

¹Cornea and Anterior Segment Services, Shantilal Shanghvi Cornea Institute, LV Prasad Eye Institute, Hyderabad, Telangana, India.



*Corresponding author: Bikram Dam,

Cornea and Anterior Segment Services, Shantilal Shanghvi Cornea Institute, LVPEI, Hyderabad, Telangana, India.

doctorvikramdam@gmail.com

Received: 14 August 2023 Accepted: 02 February 2024 EPub Ahead of Print: 27 May 2024 Published: 23 June 2024

DOI

10.25259/JORP_37_2023

Ouick Response Code:



ABSTRACT

Tenons patch graft (TPG) has been in common therapeutic use for a variety of ocular disorders. We present a case report of a 20-year-old female who presented to us with the left eye corneal perforation with cystic changes in the iris along with its prolapse managed with TPG alongside iris abscission resulting in fine integration of TPG, along with cornea and subsequent visual restoration by management of traumatic membranous cataract.

Keywords: Tenons patch graft, Corneal perforation, Iris cyst, Traumatic cataract

INTRODUCTION

Cornea, by virtue of its location, is very prone to environmental insults and is the most common site of eye injury.[1] In developing countries due to the limited availability of tertiary eye care and affordable health-care facilities, eye injuries are frequently neglected. Old corneal tears remain a potential area of weakness, subsequently leading to corneal perforations. Corneal perforations with intraocular content extrusion are associated with significant ocular morbidity and warrant urgent intervention.

Various management options have been described in the literature for globe restoration, and which encompasses from tissue adhesive to corneal transplantation depending on the location, size, contents, and causative etiology of the perforations.

The principle of using autologous tissue is beneficial due to the immunological advantages, reduced chances of graft rejection, economic advantages, and reduced dependence on eye banks in an already tissue-deficient setting. This also provides the added advantage of successful future grafts as it prevents heterogenic sensitization.^[2]

Tenons patch graft (TPG) has been previously described in the literature for repairing traumatic scleral perforations and leaking trabeculectomy blebs and pterygium surgeries.[3]

Vajpayee^[4] gave the first description of the use of autologous tenon's tissue as a patch graft, that was presented as part of the of video series of the American Academy of Ophthalmology, and since then, it has been used usually for perforations of size 3-5 mm, but its use in bigger perforations^[5] also finds mention in literature.

There is a dearth of available literature on the use of TPG in perforations post old neglected corneal tears and the surgical options of suturing a very fragile cornea vis-a-vis TPG and its integration in cornea and the future visual outcome.

This is an open-access article distributed under the terms of the Creative Commons Attribution-Non Commercial-Share Alike 4.0 License, which allows others to remix, transform, and build upon the work non-commercially, as long as the author is credited and the new creations are licensed under the identical terms. ©2024 Published by Scientific Scholar on behalf of Journal of Ophthalmic Research and Practice

CASE REPORT

A 20-year-old female from Maharashtra, India, presented to our department with complaints of pain, photophobia, and diminished vision in the left eye since one month. She was locally diagnosed with corneal perforation and treated with tapering doses of topical steroids, antibiotics, and pain medications.

The patient gives a history of trauma to the left eye by grass while working in the fields around two months back.

At presentation, the affected eye had the best-corrected visual acuity (BCVA) of hand movement close to face (HMCF). Slitlamp evaluation was suggestive of a large central descemetocele with encysted iris tissue and traumatic cataract [Figure 1].

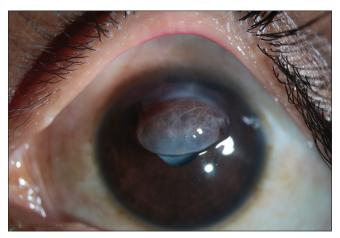

Figure 1: Slit-lamp image showing a large central descemetocele with encysted iris tissue and traumatic cataract.

Anterior segment optical coherence tomography (AS-OCT) (Optovue, Fremont, CA) imaging revealed a cystic lesion of the iris [Figure 2] and B-scan ultrasonography (USG B-Scan) (accutome connect B-scan) findings were within normal limits [Figure 3].

A diagnosis of the left eye corneal perforation 5×3 mm (V × H) was made, and the patient was planned for a twostaged procedure with TPG/corneal patch graft with iris abscission as the primary procedure followed by lens aspiration with intraocular lens implantation for visual rehabilitation.

Intraoperatively epithelial cyst excision was done and an old corneal tear noted, wound margin was then freshened and TPG secured from the inferotemporal quadrant and tucked in the defect followed up with amniotic membrane graft (AMG) overlay and secured with Fibrin glue (Tisseel Kit, Baxter AG, Vienaa, Austria) [Figure 4]. Bandage contact lens was placed at the end of the procedure.

Postoperatively, she was prescribed prednisolone acetonide 1% six times/day, moxifloxacin 0.5% four times/ day, and homatropine hydrobromide 2% thrice daily. Histopathological evaluation of the iris abscission sample was suggestive of epithelial implantation.

The patient was followed on day 1, day 7, and 5 months postsurgery. At 5-month follow-up, TPG was found to have healed properly with AS-OCT (Optovue, Fremont, CA), showing fine integration of TPG in the cornea where the TPG became compact, thin, and translucent; however, the BCVA was HMCF [Figure 5].

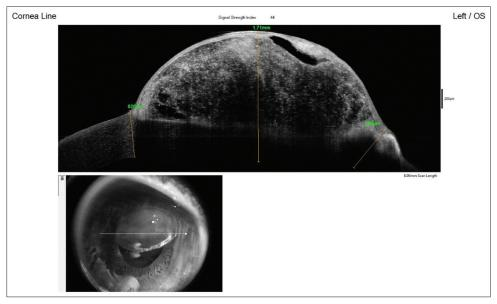

Figure 2: AS-OCT - Anterior segment optical coherence tomography (Optovue, Fremont, CA) image showing cystic lesion of the iris.

The diminished vision of the patient was explained by traumatic membranous cataract with posterior synechiae, and after an uneventful lens aspiration, synechiolysis, and IOL (Single piece) placement surgery, the BCVA improved to 20/50 on post-operative day 1 and to 20/30 on post-operative day 30 [Figure 6].

DISCUSSION

Various surgical techniques have been described in the literature to manage corneal perforations with successful closure. The aim of management in the case of corneal perforation due to any cause is to maintain

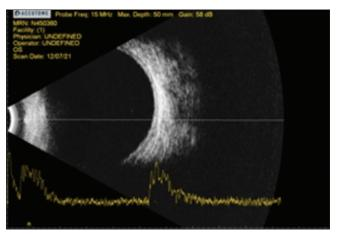

Figure 3: B-scan: Brightness scan (accutome connect B-scan) findings were within normal limits.

the integrity of the globe and visual restoration if and when feasible.

Some of the common materials in use are cyanoacrylate glue, multi-layered amniotic graft, corneal patch graft, penetrating keratoplasty, lamellar graft, and temporalis fascia lata which have their own advantages and disadvantages.

The various advantages of TPG that have led to its increased popularity are its autologous nature, inexpensive, easy accessibility, effectiveness in sealing perforations, and reduced dependence on eye banks, which are a major barrier in developing countries.^[6]

TPG has autologous fibroblasts, which have been seen to play a role in its incorporation into the host cornea without causing any significant scarring.^[7] The successful adherence into the cornea also makes the corneal tissue withstand significant stress during the anterior segment procedure, as seen in this

Korah et al. did a six-year retrospective study on 28 patients who had corneal perforations of size 3-6 mm and underwent TPG and reported healing in 20 patients with the maintenance of the anterior chamber.^[5]

Our case shows a successful wound closure and subsequent visual restoration in a patient presenting with cystic changes in the iris with an old neglected corneal tear where due to friability of tissues, suturing of wound margins was not feasible.

This case report will encourage more surgical interventions in old neglected corneal tears being managed with TPG.

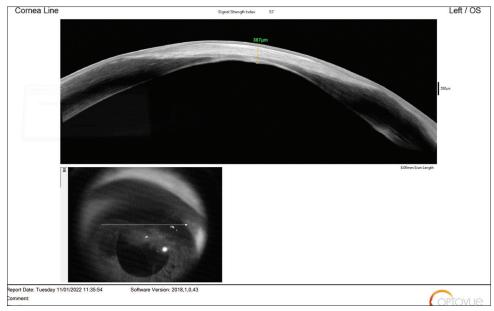

Figure 4: AS-OCT - Anterior segment optical coherence tomography (Optovue, Fremont, CA) image showing fine integration of tenons patch graft in the cornea.

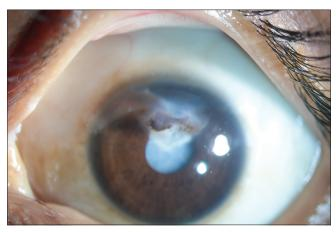

Figure 5: Slit-lamp image showing healing of tenons patch graft with traumatic cataract.

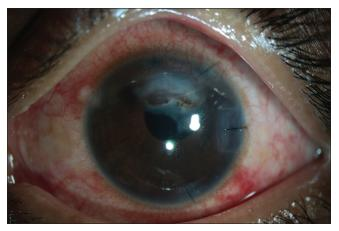

Figure 6: Slit-lamp image of the patient after an uneventful cataract surgery.

CONCLUSION

This case demonstrates the anatomical closure and visual restoration in a patient with iris cystic changes with an old corneal tear and reasserts the tensility of TPG for subsequent anterior segment surgeries.

Ethical approval

The Institutional Review Board approval is not required.

Declaration of patient consent

Patient's consent is not required as the patients identity is not disclosed or compromised.

Financial support and sponsorship

Nil.

Conflicts of interest

There are no conflicts of interest.

Use of artificial intelligence (AI)-assisted technology for manuscript preparation

The authors confirm that there was no use of artificial intelligence (AI)-assisted technology for assisting in the writing or editing of the manuscript and no images were manipulated using AI.

REFERENCES

- AlMahmoud T, Al Hadhrami SM, Elhanan M, Alshamsi HN, Abu-Zidan FM. Epidemiology of eye injuries in a highincome developing country: An observational study. Medicine (Baltimore) 2019;98:e16083.
- Deshmukh R, Stevenson LJ, Vajpayee R. Management of corneal perforations: An update. Indian J Ophthalmol 2020;68:7-14.
- Morris DA, Ramocki JM, Shin DH, Glover BK, Kim YY. Use of autologous Tenon's capsule and scleral patch grafts for repair of excessively draining fistulas with leaking filtering blebs. J Glaucoma 1998;7:417-9.
- American Academy of Ophthalmology. Tenon patch graft for corneal perforation. Available from: https://www.aao.org/ annual-meeting-video/tenon-patch-graft-corneal-perforation [Last accessed on 2022 Jun 06].
- Korah S, Selvin SS, Pradhan ZS, Jacob P, Kuriakose T. Tenons patch graft in the management of large corneal perforations. Cornea 2016;35:696-9.
- Sharma N, Singhal D, Maharana PK, Vajpayee RB. Tuck-in tenon patch graft in corneal perforation. Cornea 2019;38:951-4.
- 7. Maharana PK, Singhal D, Sahay P, Titiyal JS. Tenon patch graft for corneal fistula: A rare entity treated by a simple technique. Case Rep 2017;2017:bcr-2017.

How to cite this article: Joshi VP, Dam B. Tenons patch graft in management of old corneal tear - A case report. J Ophthalmic Res Pract. 2024;2:24-7. doi: 10.25259/JORP_37_2023